CASE REPORT / OLGU SUNUMU

Endoscopic treatment of anastomotic leakage with fibrin glue

Anastomoz kaçağının endoskopik olarak fibrin glue ile tedavisi

Kemal Peker¹, İsmail Demiryılmaz², İsmayil Yılmaz¹

ABSTRACT

Surgeons have been using sutures made up of different materials to reunite disrupted tissues, throughout centuries. But these materials may have certain disadvantages like foreign body reaction, infection, scarring, need for removal and cost. Their application is time-consuming and needs skill and experience. Whereas tissue adhesives is one of alternative to conventional suturing and has some additional advantages. The use of fibrin glue, as in concentrated human fibrinogen in combination with thrombin for hemostasis and tissue adhesion has been an important advance in a variety of surgical applications. The purpose of this study is to share our experience about fibrin glue.

Key words: Anastomotic leakage, tissue adhesives, endoscopy

INTRODUCTION

Fibrin glue is a unique surgical hemostatic/adhesive material that is being utilized with increasing frequency in a variety of surgical situations. In practice, it is a two-component system in which a solution of concentrated fibrinogen and factor XIII are combined with a solution of thrombin and calcium in order to form a coagulum, simulating the final stage of the clotting cascade. Once the thrombin/calcium is combined with the fibrinogen/factor XIII, a fibrin clot forms in seconds, or somewhat slower if a more dilute form of thrombin is used [1,2]. Here we introduce a fistula patient who had been administered fibrin glue to repair his enterocutaneous fistula which is developed after an anastomotic leakage.

ÖZET

Yüzyıllardır cerrahlar dokuları onarmak için farklı malzemelerden yapılmış sütürleri kullanmaktadırlar. Ancak, bu materyallerin yabancı cisim reaksiyonu ve iltihap gibi bazı dezavantajları mevcuttur. Bunlarla birlikte, operasyon sahasında skar dokusu oluşturdukları gibi maliyeti de artırmaktadırlar. Diğer bir yandan, bu yöntemlerle onarım beceri, tecrübe ve daha fazla zaman gerektirmektedir. Oysaki doku yapıştırıcıları konvansiyonel yöntemlere bir alternatif olup bazı avantajları da mevcuttur. Trombin ile kombine halde yoğunlaştırılmış haldeki insan fibrinojeni olarak fibrin yapıştırıcı kullanımı, hemostaz ve dokuların yapışmasında önemli avantajlar sağlamaktadır. Bu çalışmamızdaki amacımız, fibrin glue ile ilgili deneyimimizi paylaşmaktır.

Anahtar kelimeler: Anastomoz kaçağı, doku yapıştırıcı, endoskopi

CASE PRESENTATION

20 year-old male patient has undergone total proctocolectomy, ileal pouch anal-anastomosis (IPAA) and protective ileostomy operation for familial polyposis coli (FAP). On post-operative fifth day, fecal drainage from drain catheters occurred, patient had leukocytosis on complete blood count with a body temperature of 39°C. In this state, medical therapy was continued. On postoperative 13th day, patient's body temperature was normalized, with a leukocyte value in normal range and patient was discharged with a controlled fistula. On postoperative 20th day, patient has undergone a flexible rectoscopy and a dehiscence observed on the anastomotic line (Figure 1)

¹ Erzincan University Department of General Surgery, Erzincan, Turkey

² İbni Sina State Hospital Department of General Surgery, Kayseri, Turkey

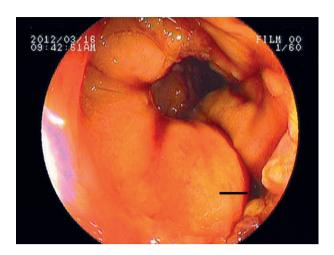

Figure 1. Anastomotic dehiscence is observed on endoscopic evaluation

Povidone-iodine solution injected though endoscope into the defect on anastomotic line and was observed from external fistula opening. 45 days later, rectoscopic re-evaluation of the patient revealed that defect on anastomotic line became larger. On the second endoscopy, internal fistula aperture was found to be larger. Meanwhile granulation tissue on the fistula tract was debrided. 4 ml of fibrin glue was injected into the fistula line and the mucosal edges brought closer with endoscopic clips. On the tenth day of endoscopic intervention a control endoscopy was done. We observed that the inner opening of fistula was obliterated. (Figure 2)

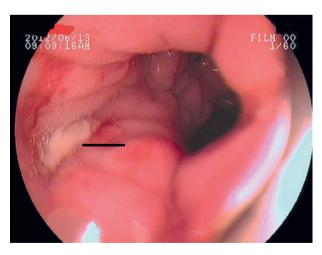

Figure 2. Endoscopic image of obliterated inner fistula opening following injection of fibrin glue

Ileostomy was closed on the same hospitalization. Patient was discharged with no postoperative complication. On sixth month follow-up no signs of recurrence was observed.

DISCUSSION

Familial adenomatous polyposis is an autosomal dominant disease characterized by the presence of numerous adenomatous polyps in colon. The polyps inevitably develop into cancer in 10 to 15 years after first their appearance, and to prevent cancer development, the only available treatment at present is total proctocolectomy [3,4] Restorative proctocolectomy with IPAA now has been accepted as the standard surgical procedure for FAP [5]. At present, there are many treatment options suggested for treatment of postoperative lower enteroatmospheric fistulas, but no standardized treatment can be systematized as a guideline [6]. We wanted to share our experience in treatment of a fistula which is occurred due to a postoperative anastomotic leakage and treated with fibrin glue administration.

The principle behind the use of fibrin glue is adopted from wound healing. The first phase of wound healing is inflammation, which involves formation of thrombus through series of events in coagulation cascade. The final outcome is conversion of fibrinogen to fibrin. Fibrin glue augments the induction of entire process of wound healing, as whole of the coagulation cascade is bypassed and ready-made fibrin is immediately produced with its adhesive function, due to fibrin polymers [7].

Nowadays, fibrin glue injection is used at low output fistulas that can be reached endoscopically. However, extensive studies should be conducted in order that we can say that fibrin glue injection is an alternative option at anastomotic leakages.

REFERENCES

- Currie LJ, Sharpe JR, and Martin R. The use of fibrin glue in skin grafts and tissue-engineered skin replacements: A review. Plast Reconstr Surg 2001;108:1713-262.
- Aksoy H, Apikoğlu-Rabus Ş, Uras F, et al. Evaluation of the effect of fibrin glue prepared from single-donor plasma on wound healing in rats. Hacettepe University Journal of the Faculty of Pharmacy 2009;29:83-93.
- Bulow S. Familial polyposis coli. Danish Med Bull 1987;34:1–15.
 Palanivelu C,Jani K, Sendhilkumar K, et al. Laparoscopic restorative total proctocolectomy with ileal pouch anal anastomosis for familial adenomatous polyposis. JSLS 2008;12:256-261.
- Lee SH, Ahn BK, Chang HK, Baek SU. Adenocarcinoma in ileal pouch after proctocolectomy for familial adenomatous polyposis: Report of a Case. J Korean Med Sci 2009;24:985-988.
- Rio PD, Dell 'Abate P, Soliani P, Ziegler S, Arcuri M, Sianesi M. Endoscopic treatment of esophageal and colo-rectal fistulas with fibrin glue. Acta Biomed 2005;76:95-98.
- Saxena S, Jain P, Shukla J. Preparation of two component Fibrin Glue and its clinical evaluation in skin grafts and flaps. Indian J Plast Surg 2003;36:14-17.